head ↑

left





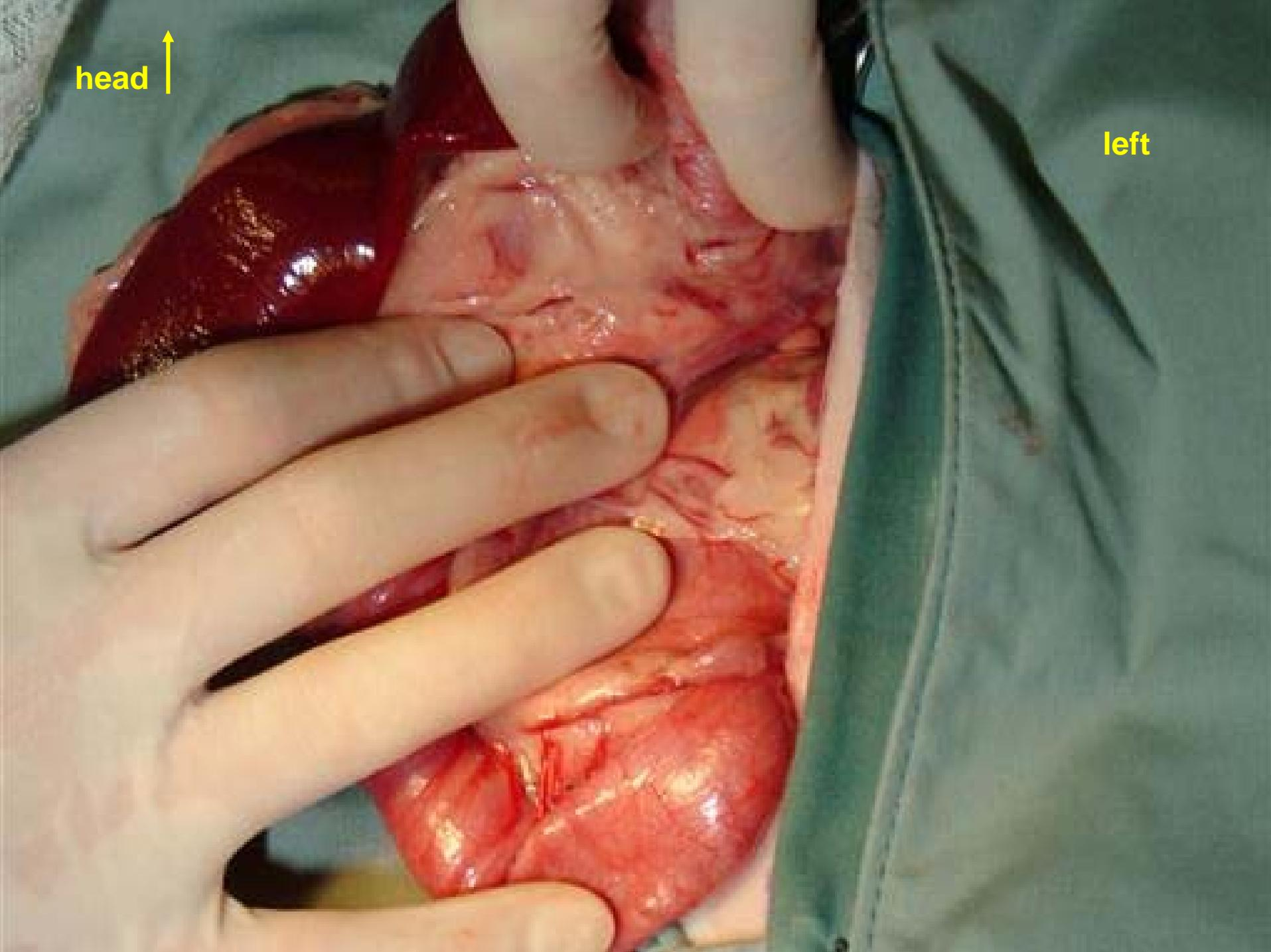

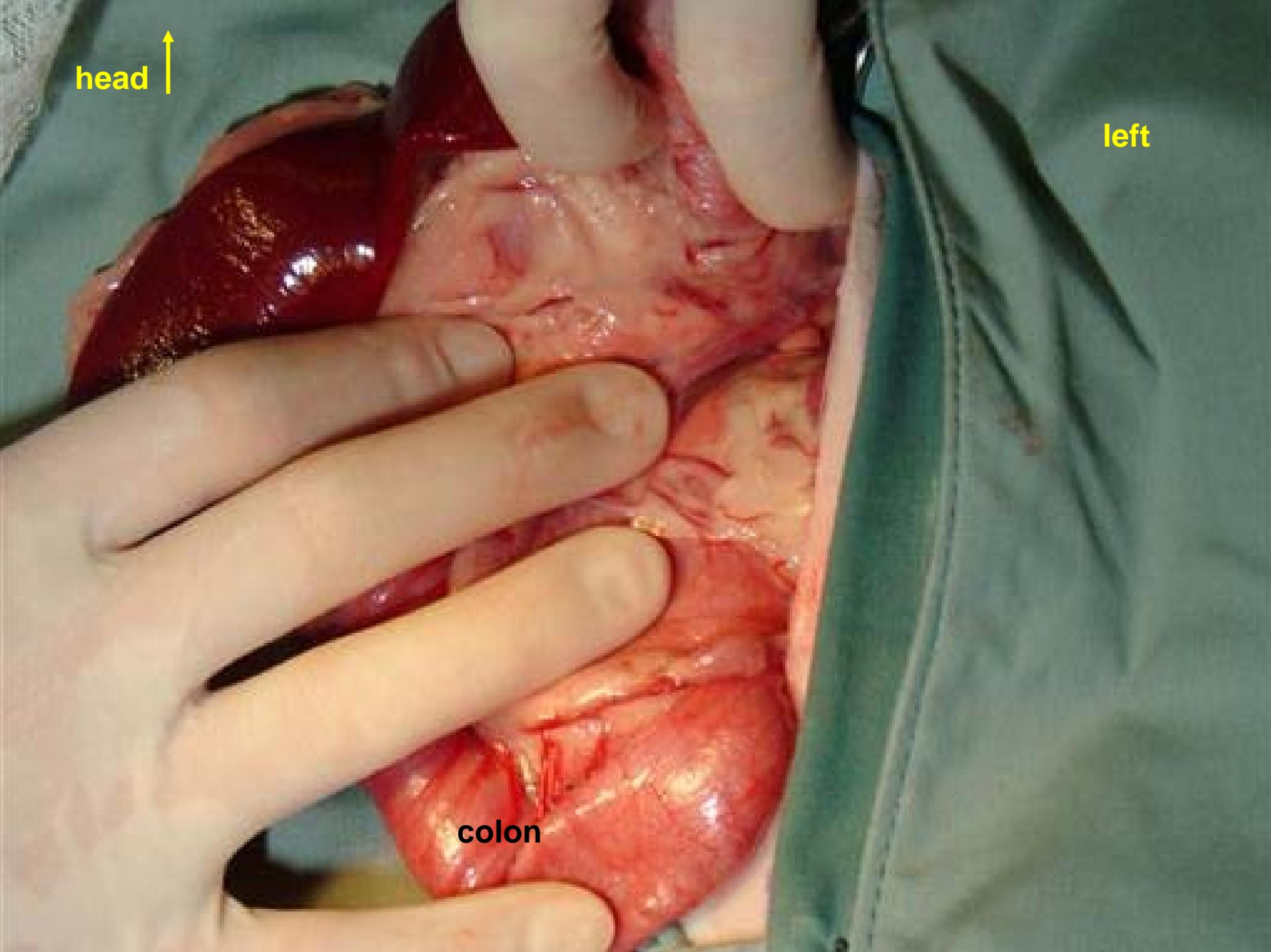

head

left

colon

head

left

left trough
region

colon

head

mesocolon

colon

left

left trough
region





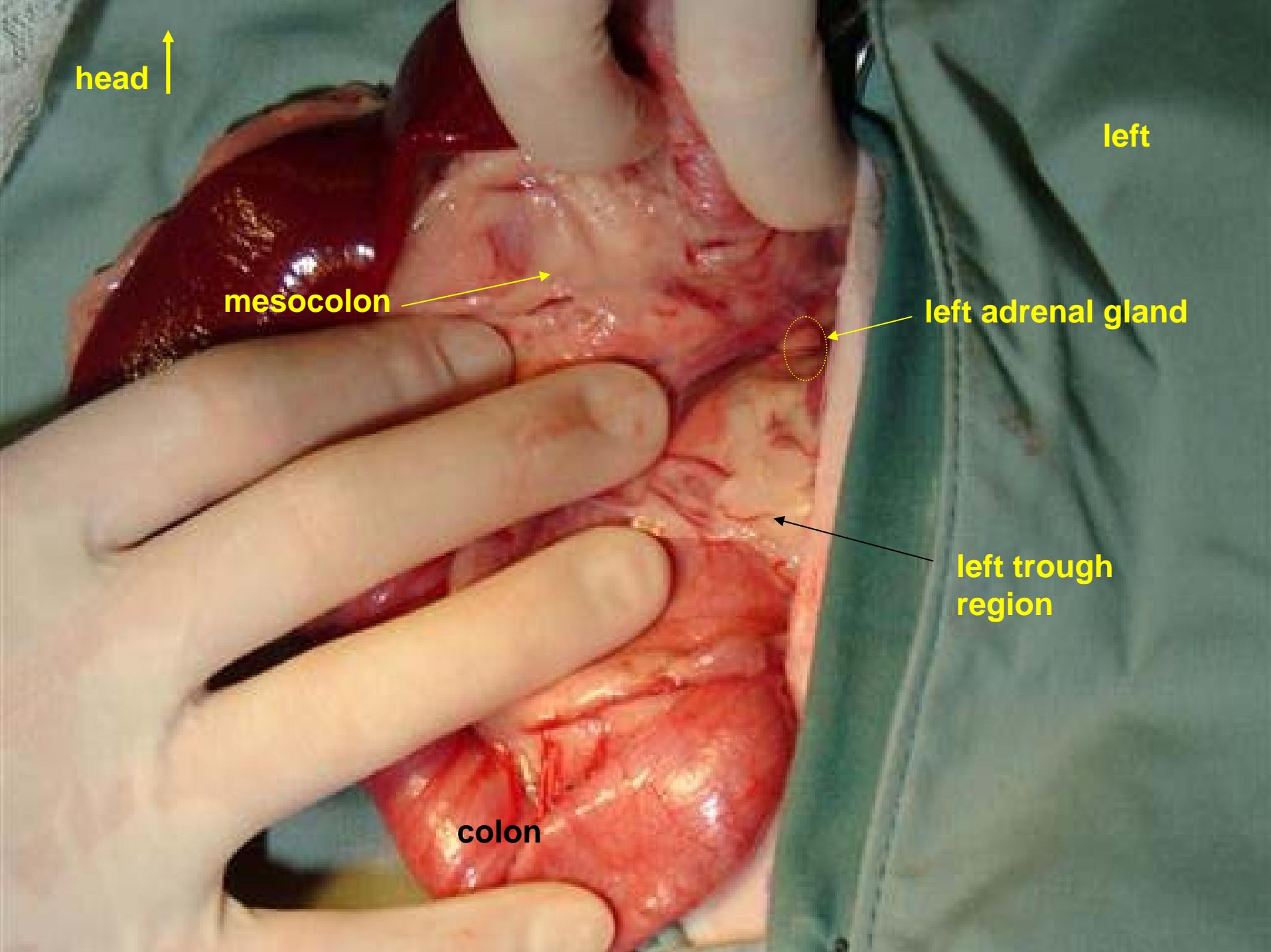

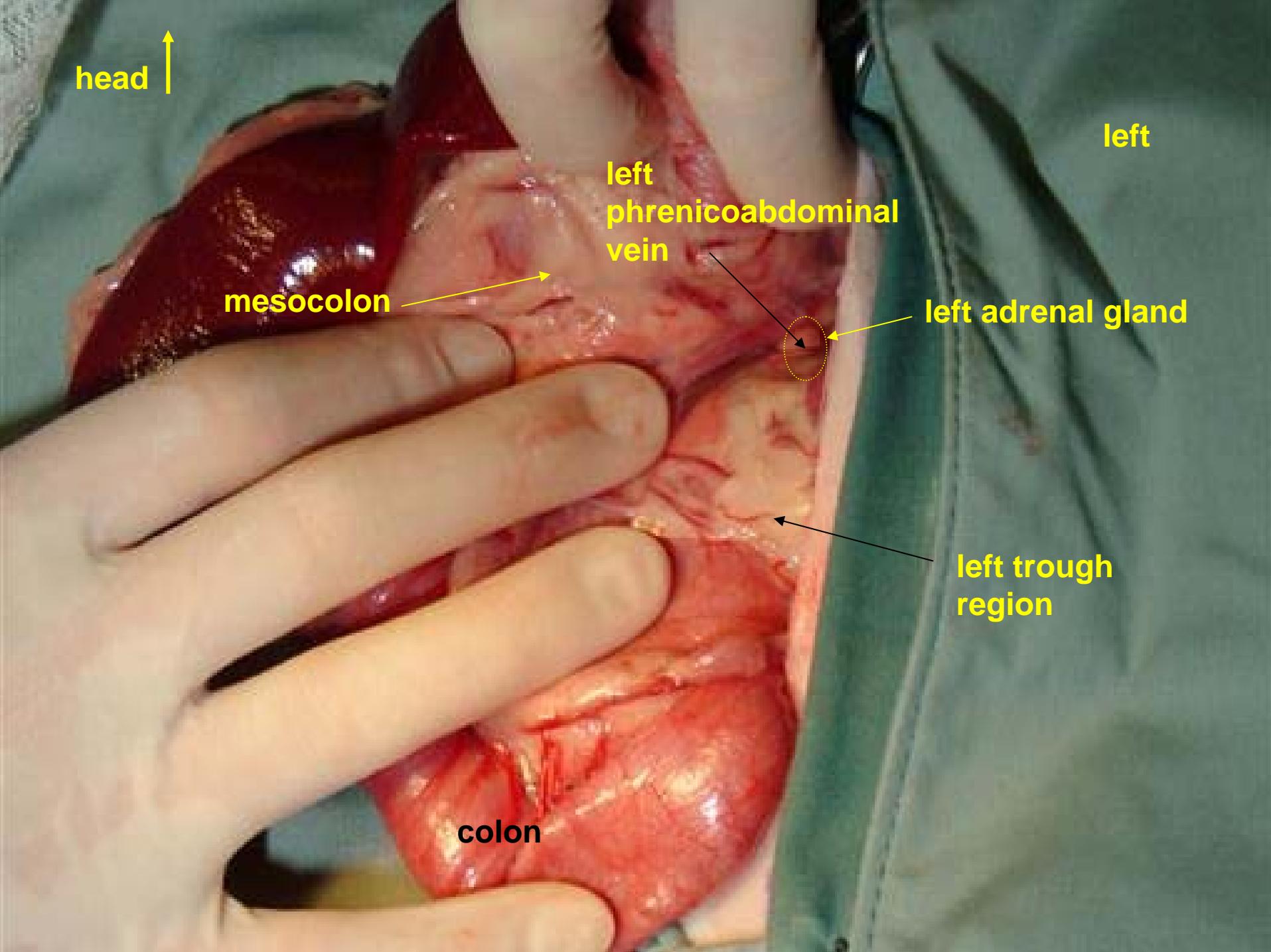

head

left



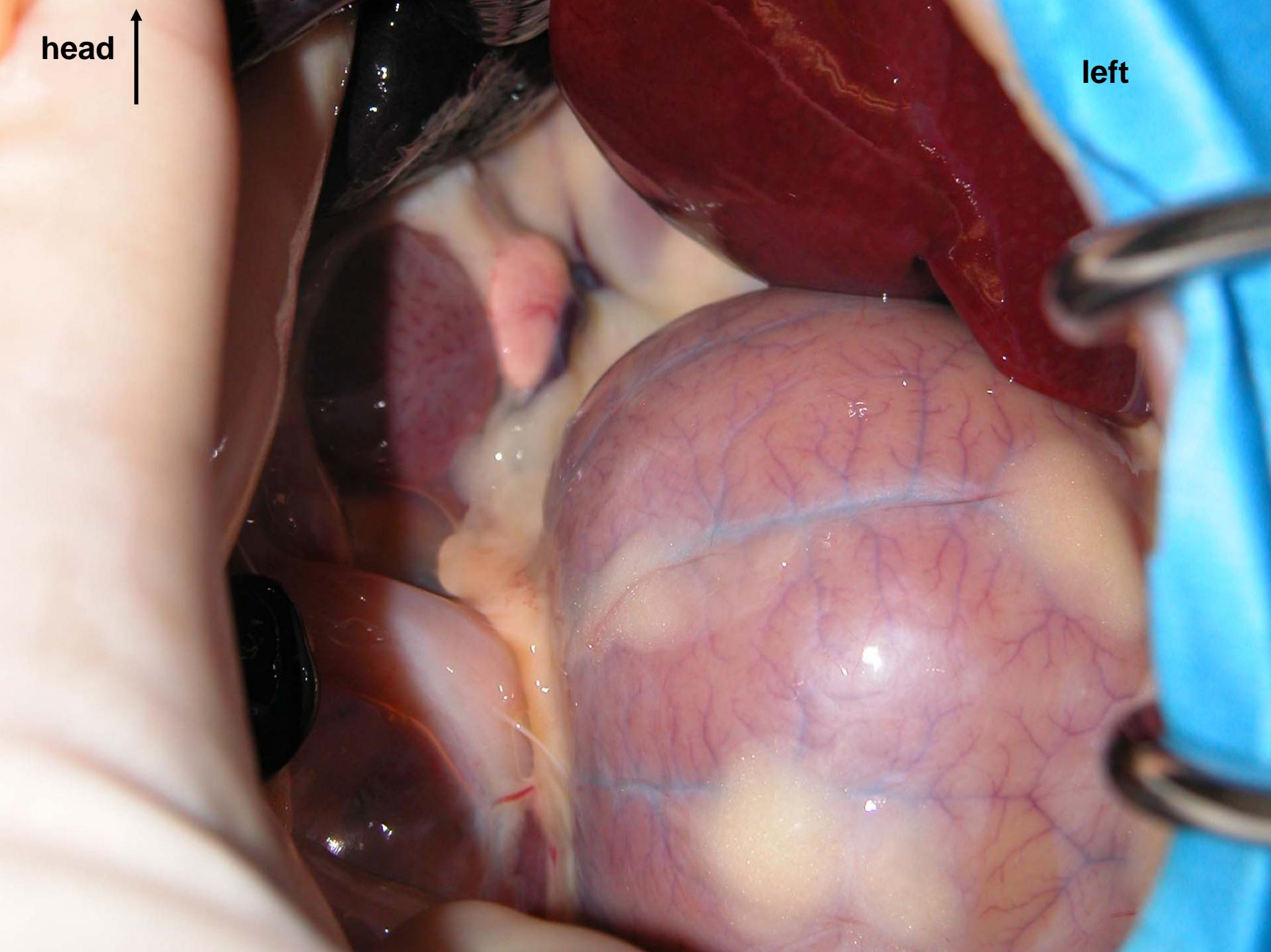

head

left

left kidney

head

left

left lateral
liver lobe

left kidney

head

left

left lateral
liver lobe

spleen

left kidney

head ↑

left

left
adrenal
gland

left lateral
liver lobe

spleen

left kidney

head ↑

left

left
adrenal
gland

spleen

left lateral
liver lobe

left
phrenicoabdominal
vein

left kidney

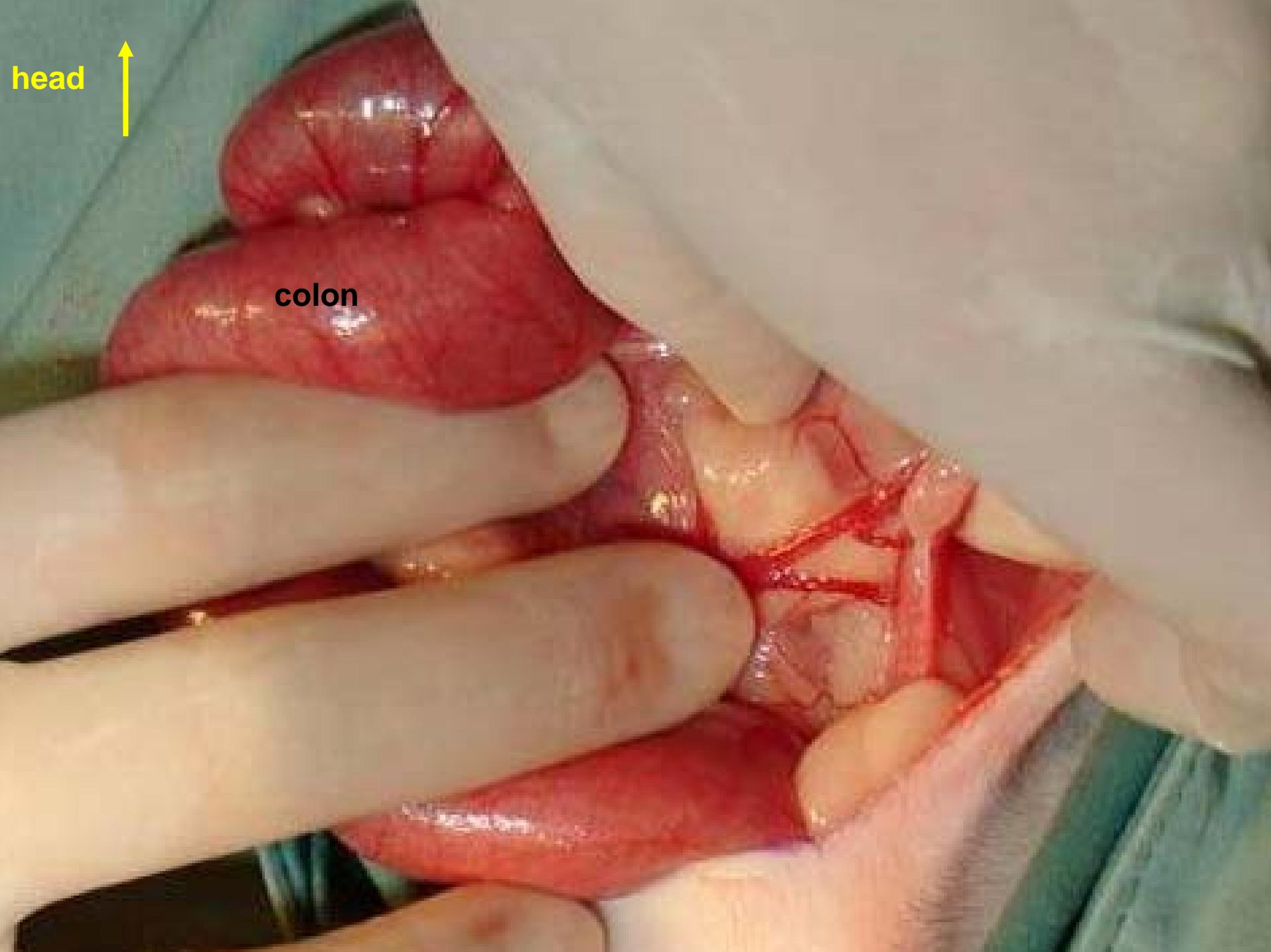

head

colon









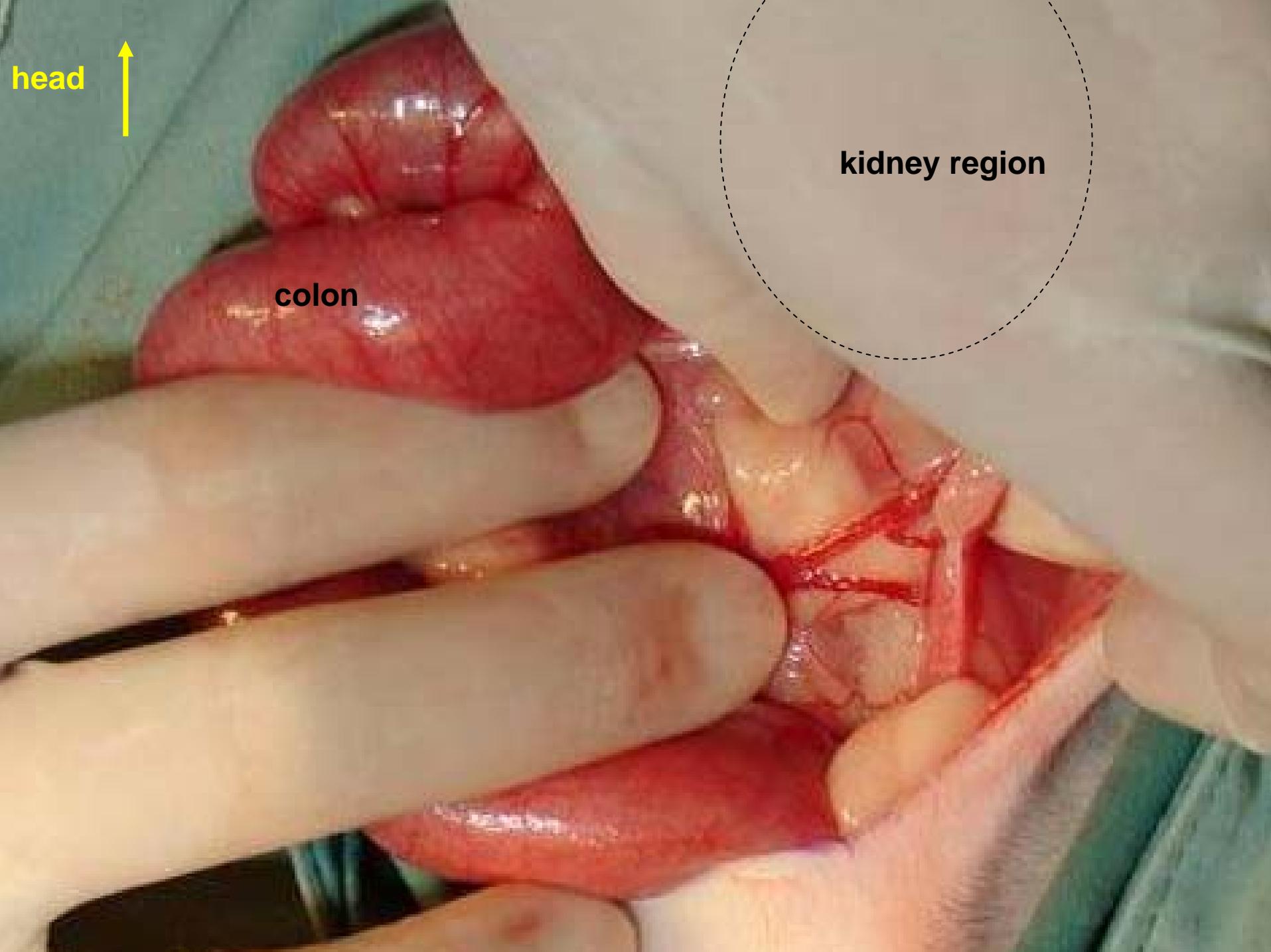

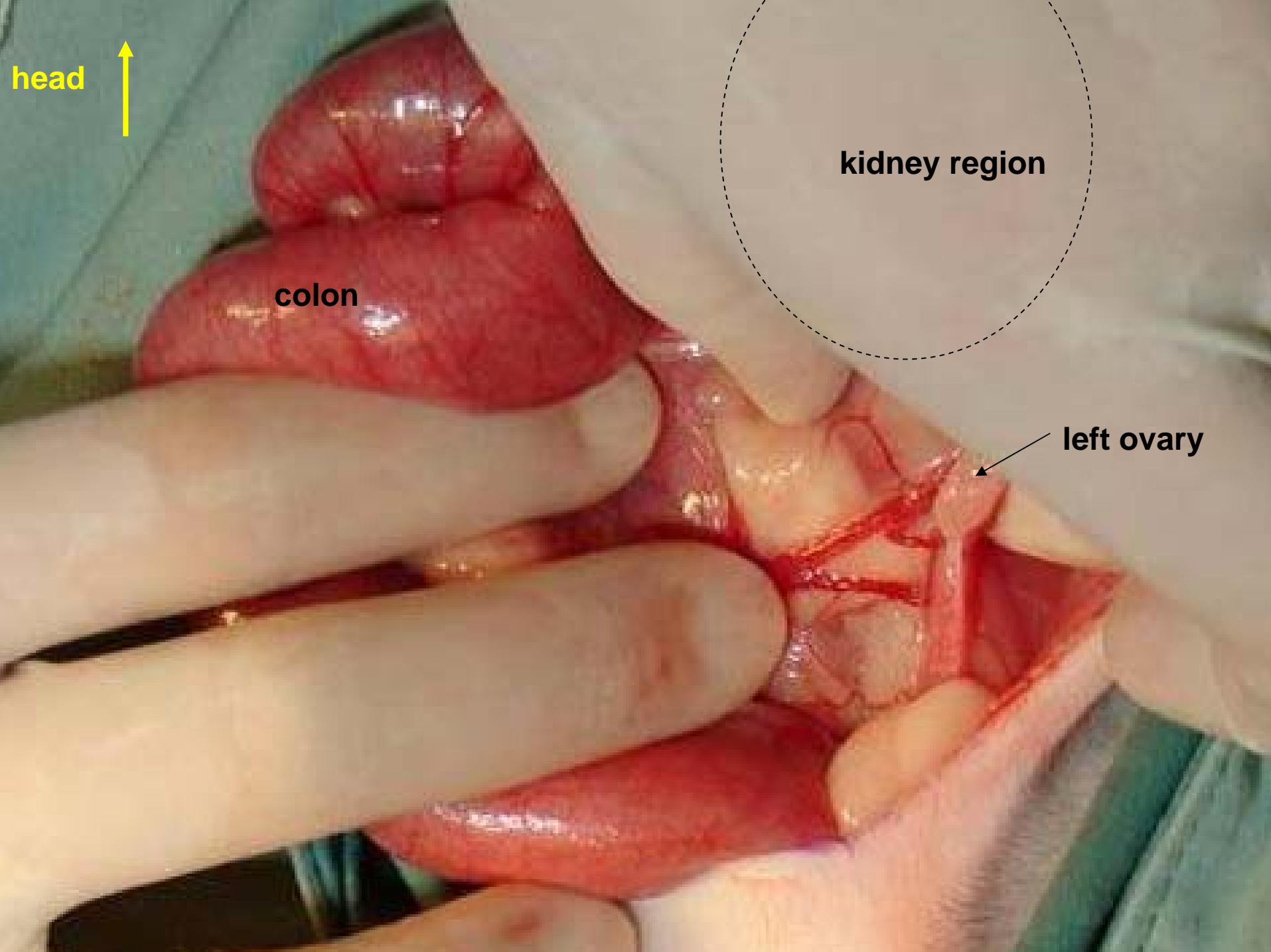

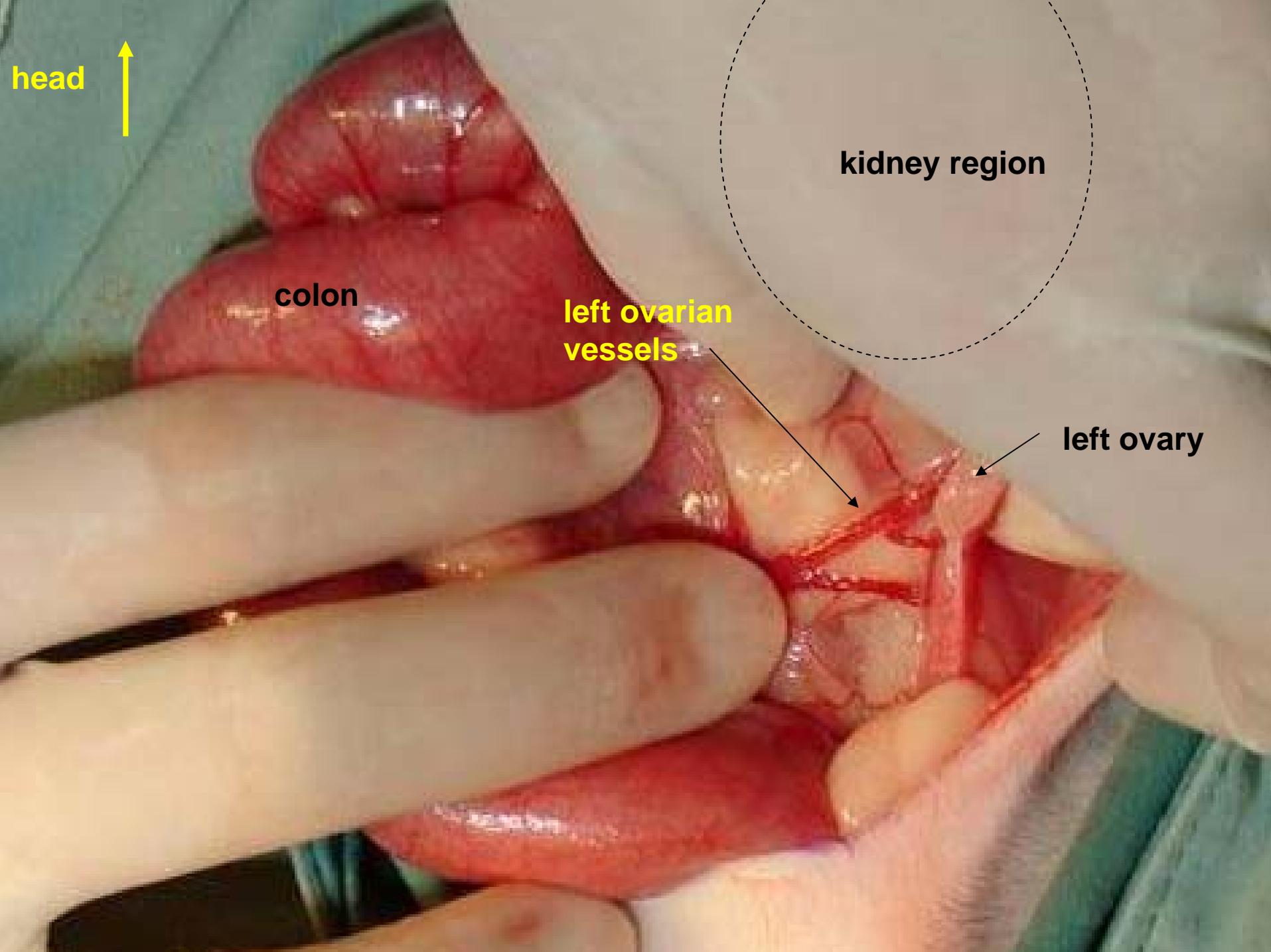

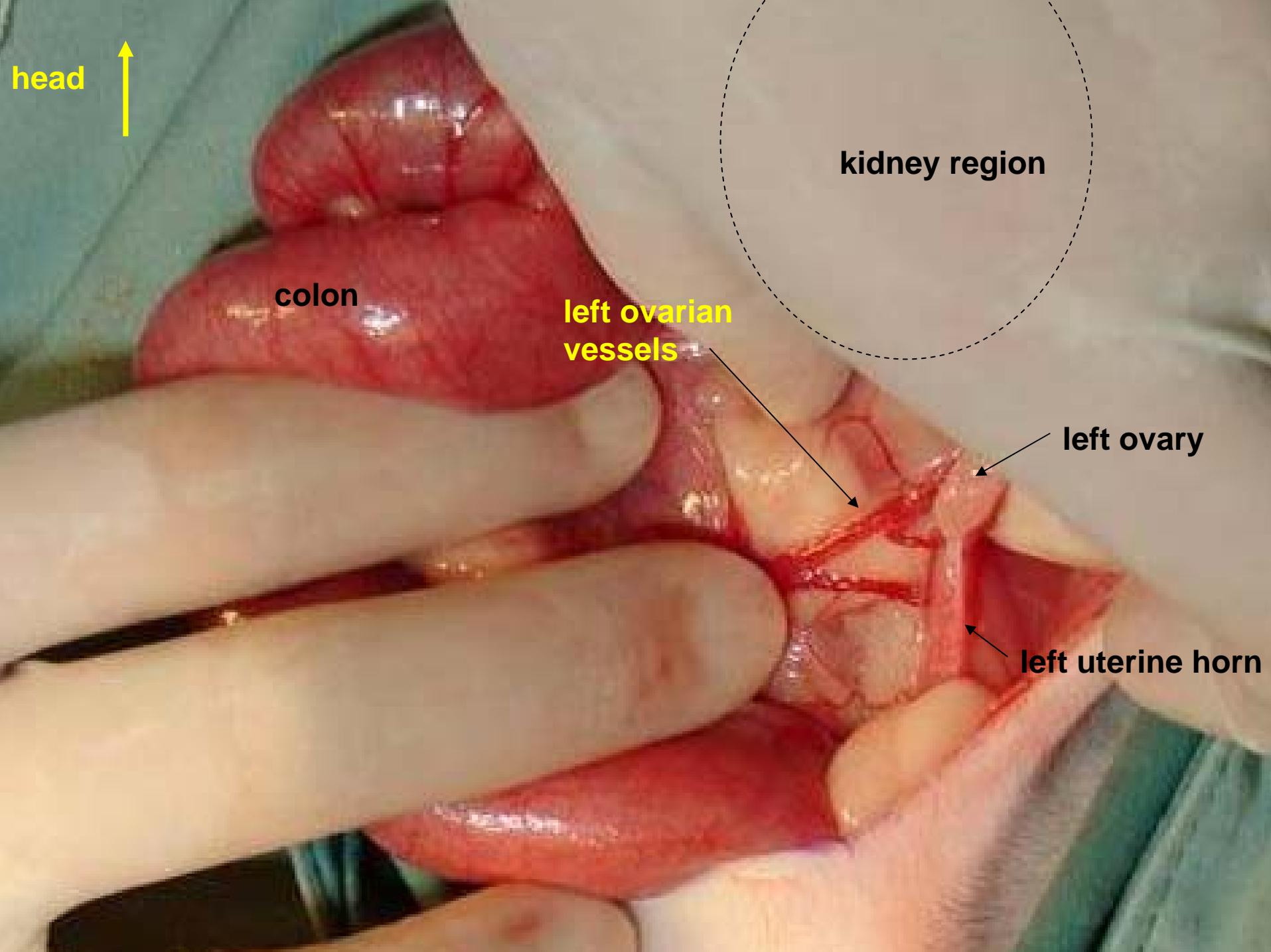

← head



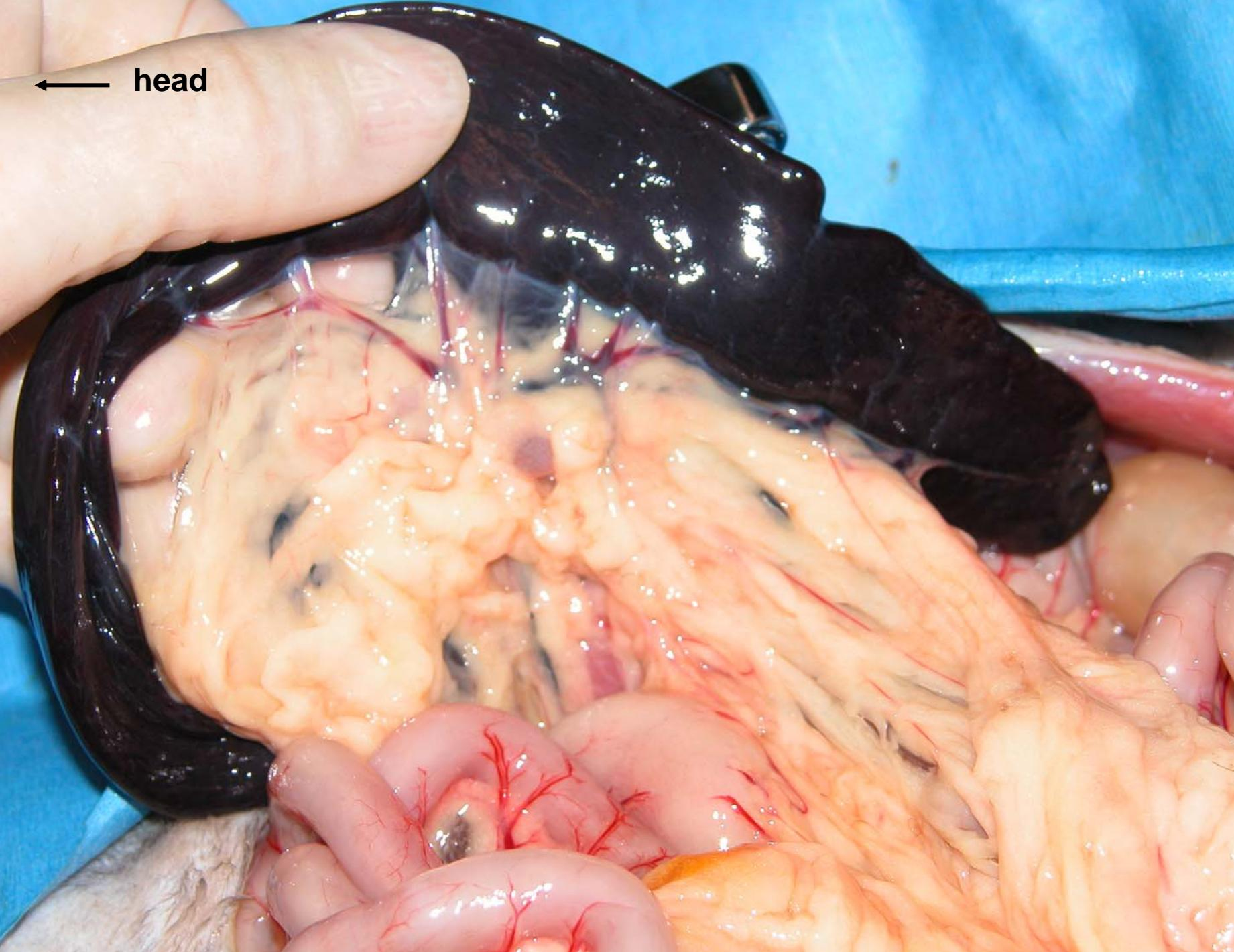

← head

left body wall

← head

left body wall

spleen

← head

left body wall

spleen

jejunum

← head

left body wall

spleen

greater omentum

jejunum





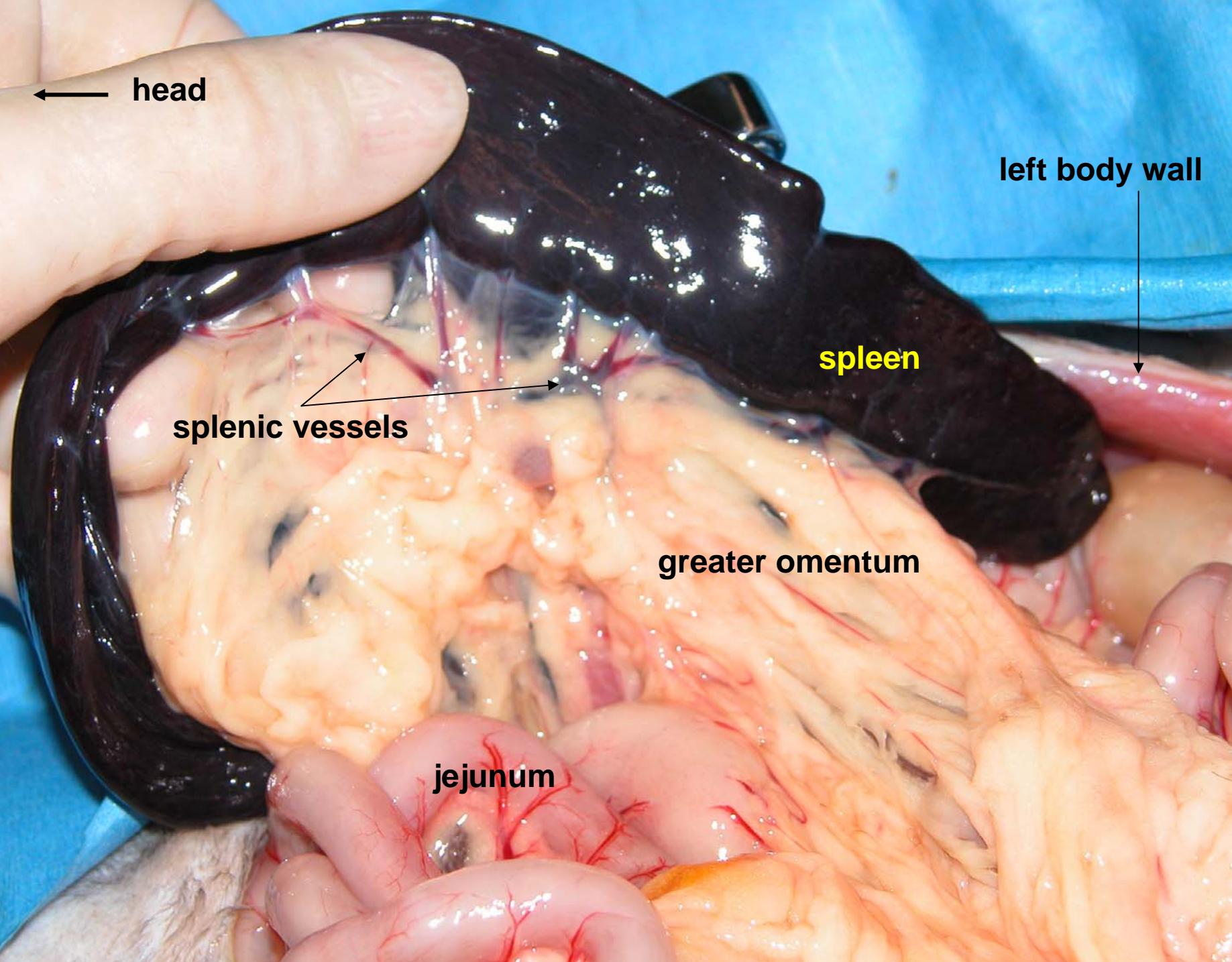

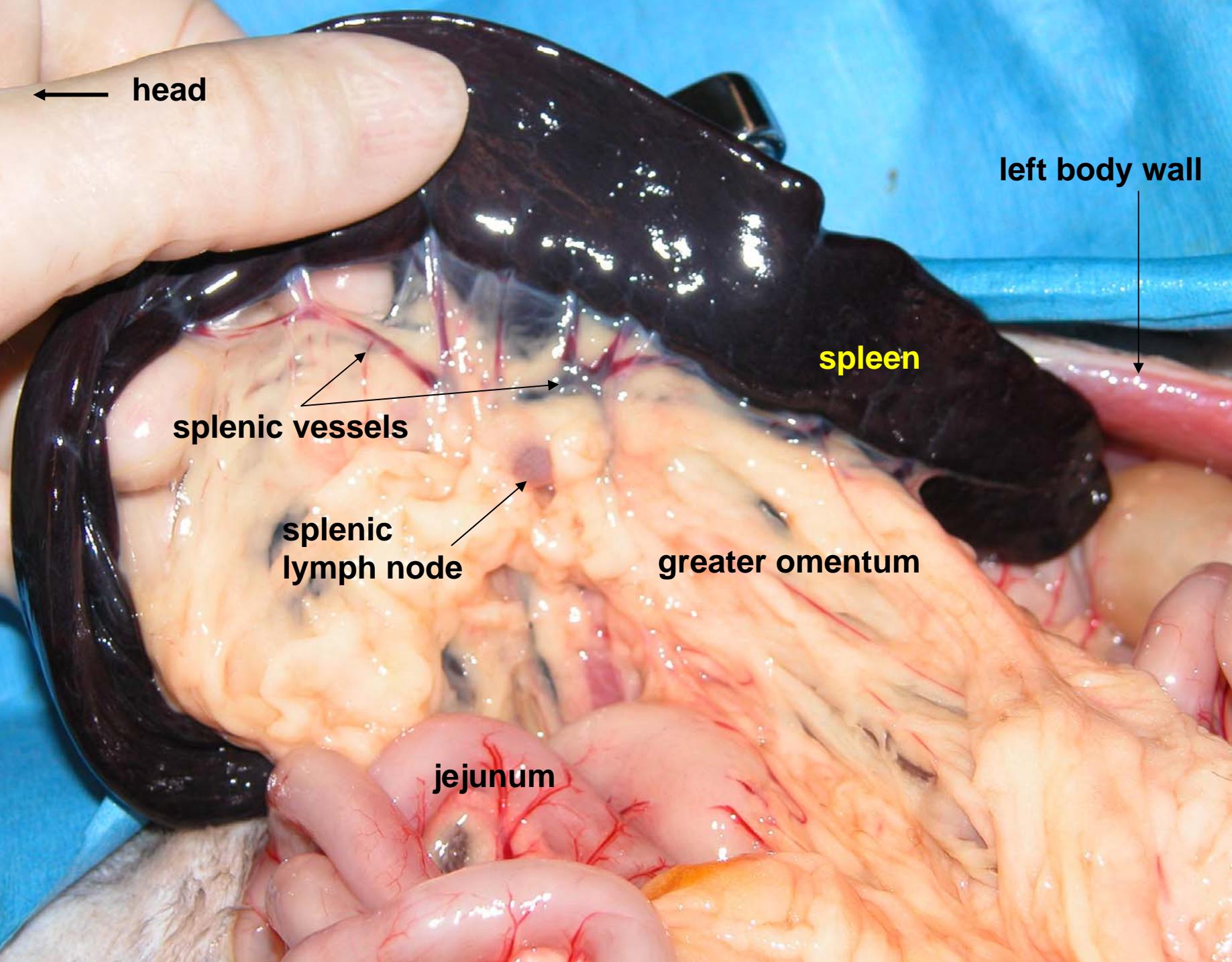

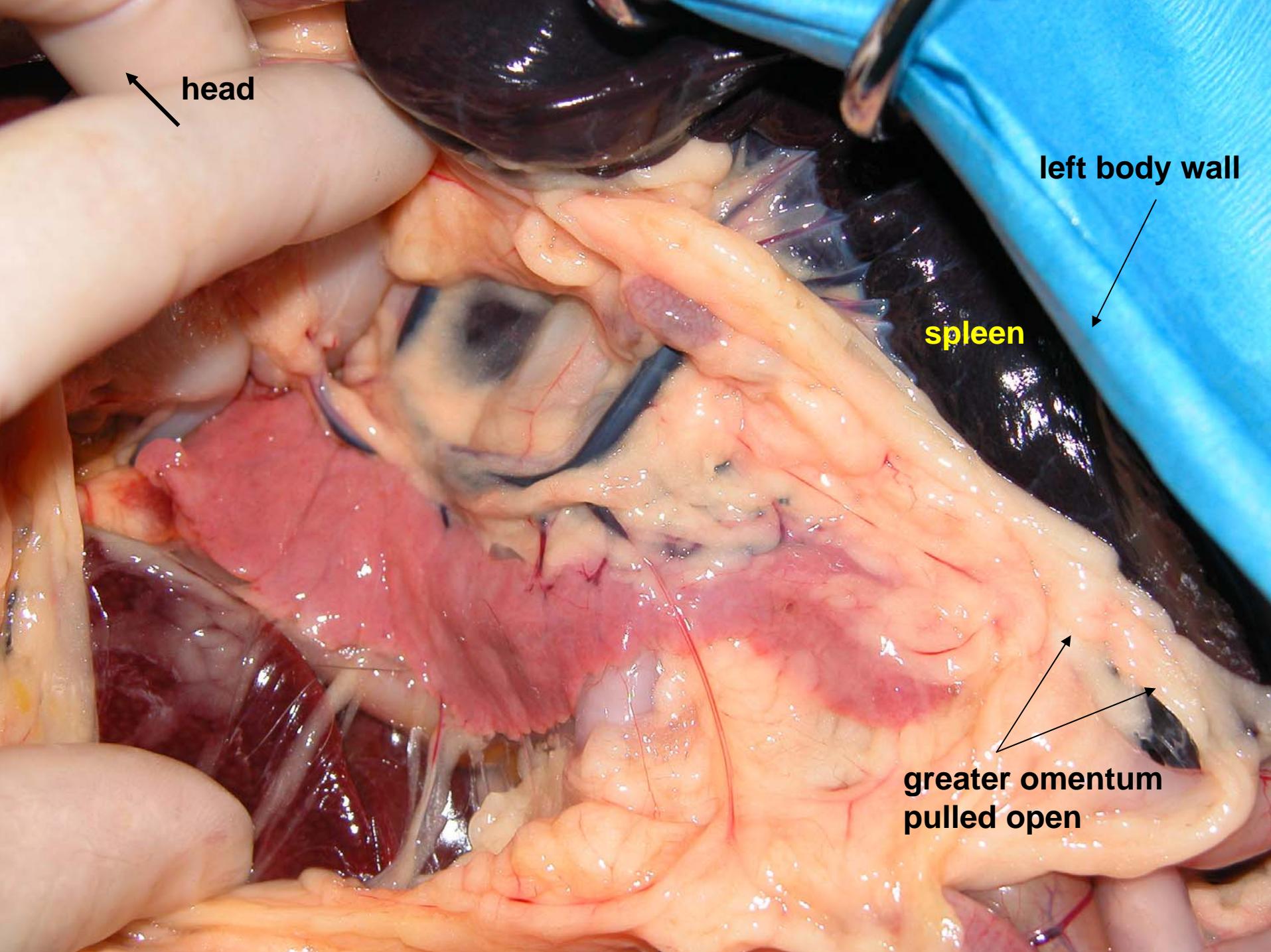

head

left body wall

spleen

**greater omentum
pulled open**



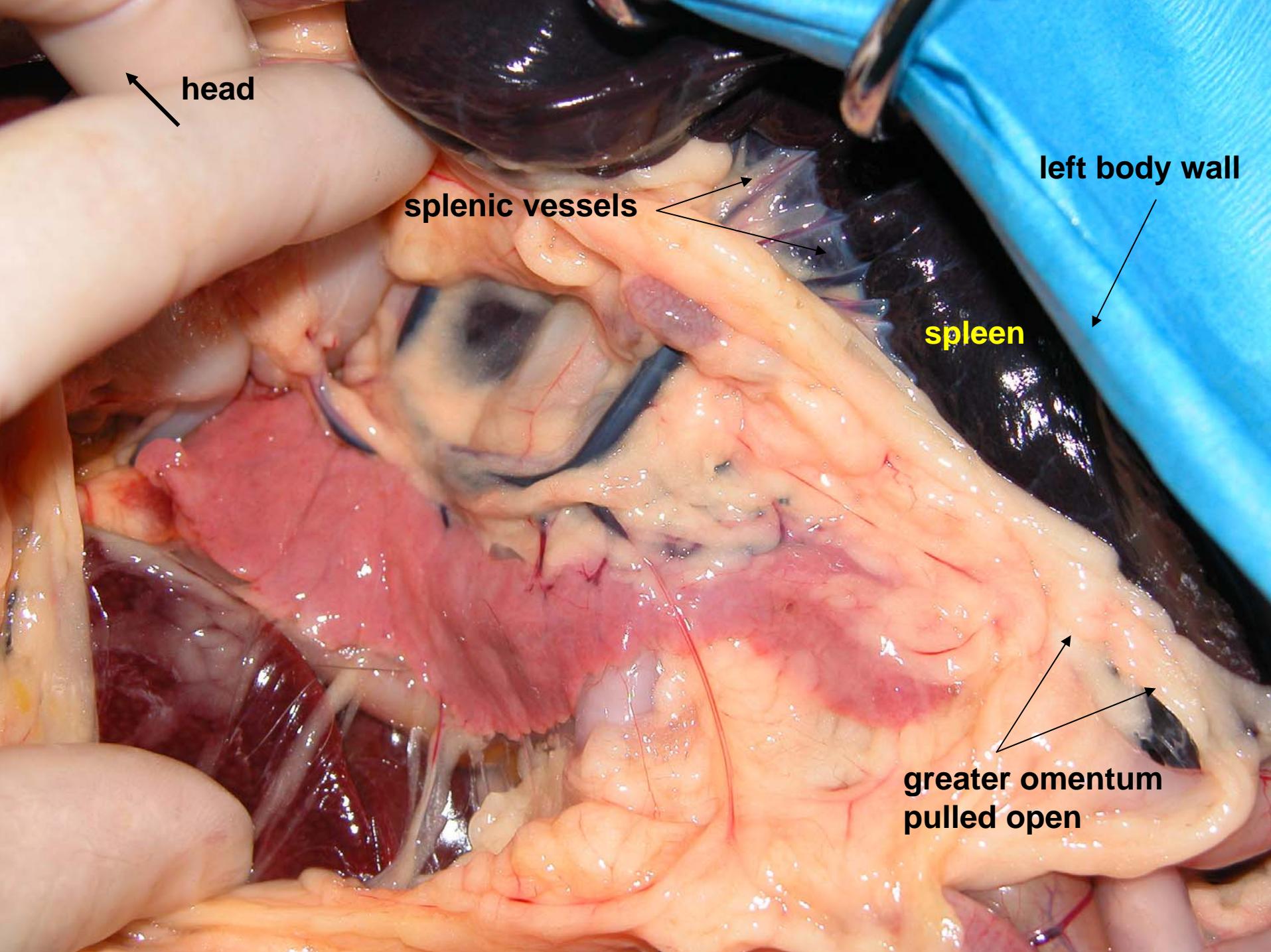

head

splenic vessels

left body wall

spleen

**greater omentum
pulled open**

head

splenic vessels

left body wall

spleen

left limb of pancreas

**greater omentum
pulled open**

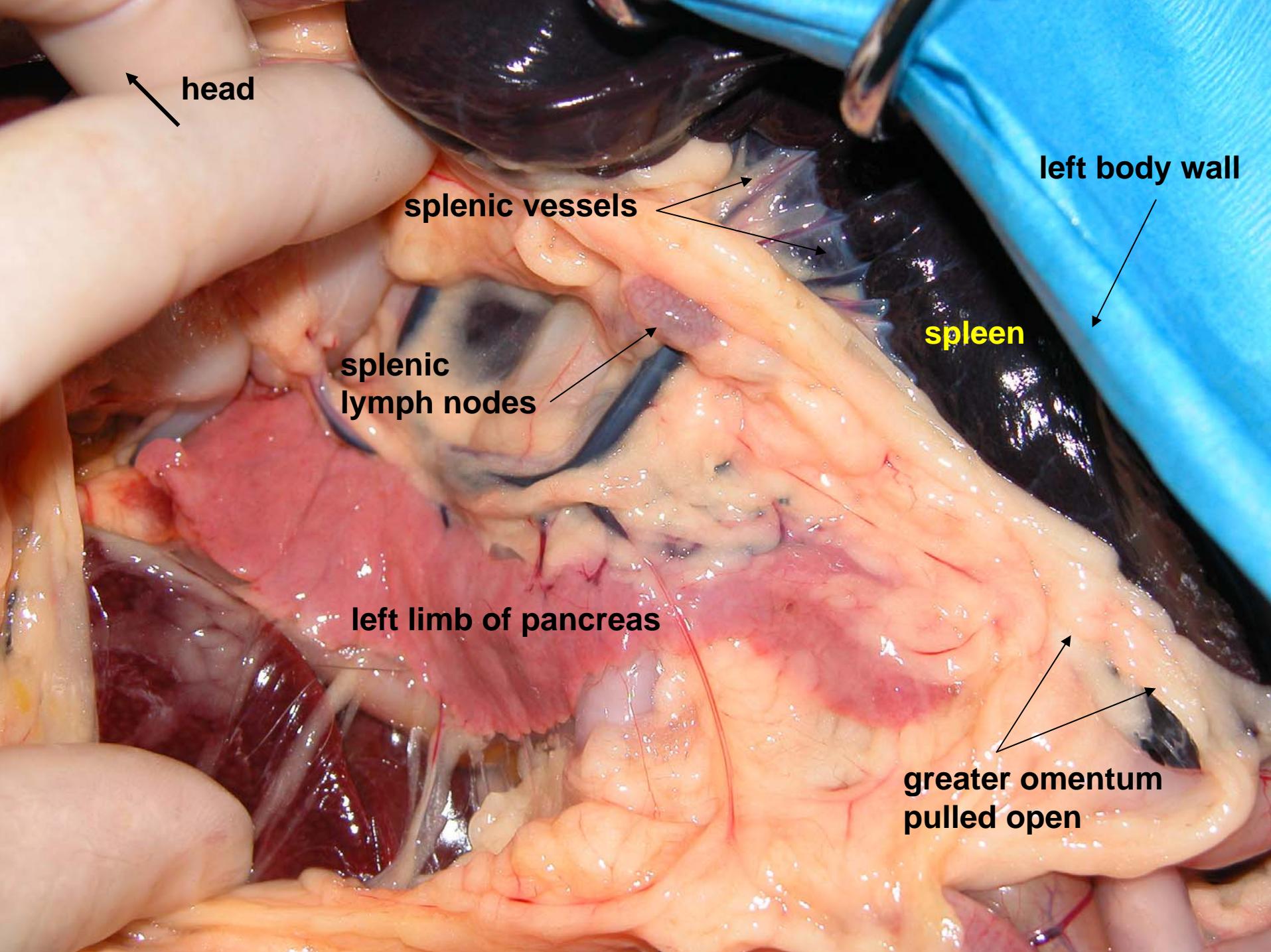

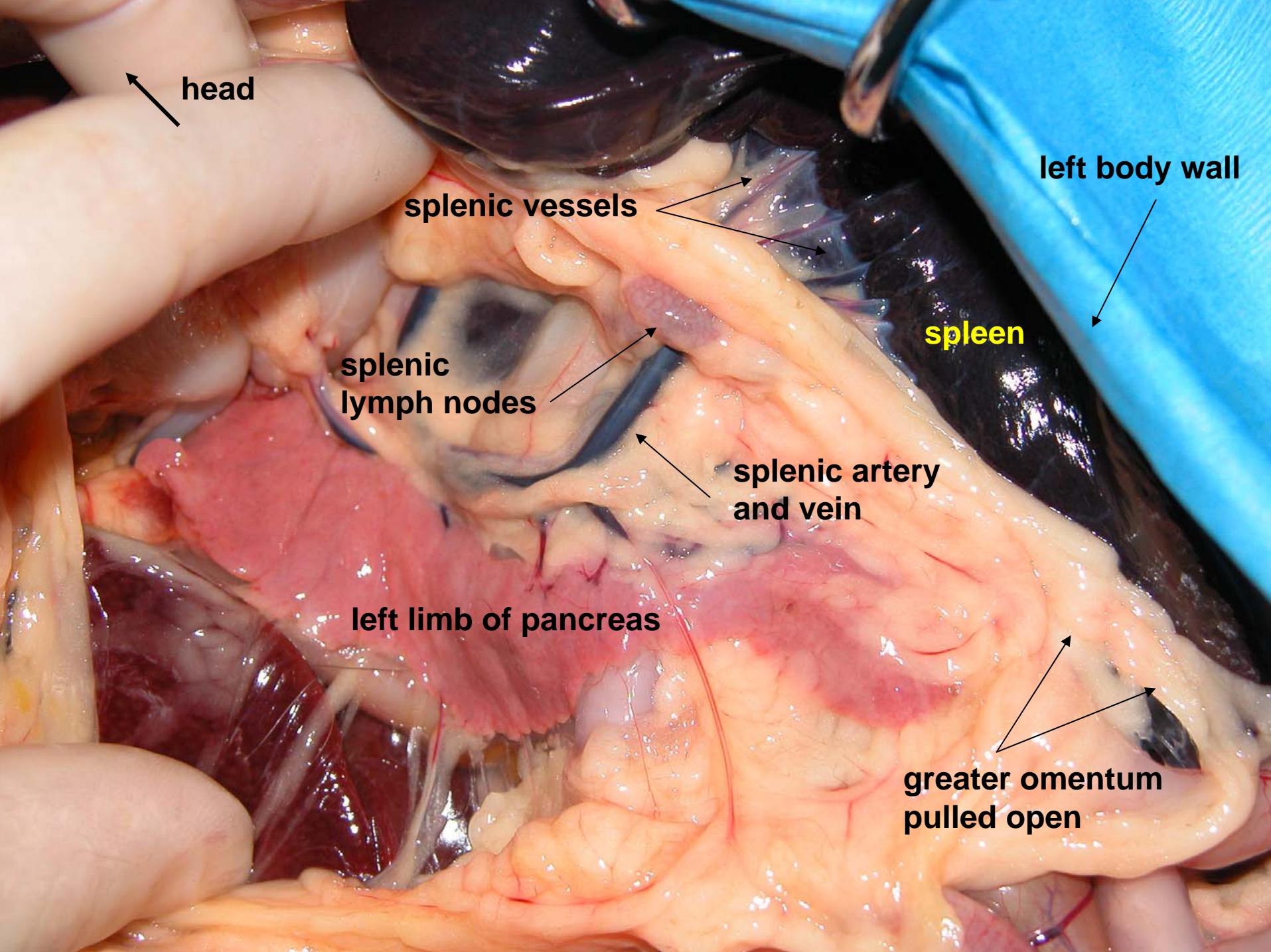

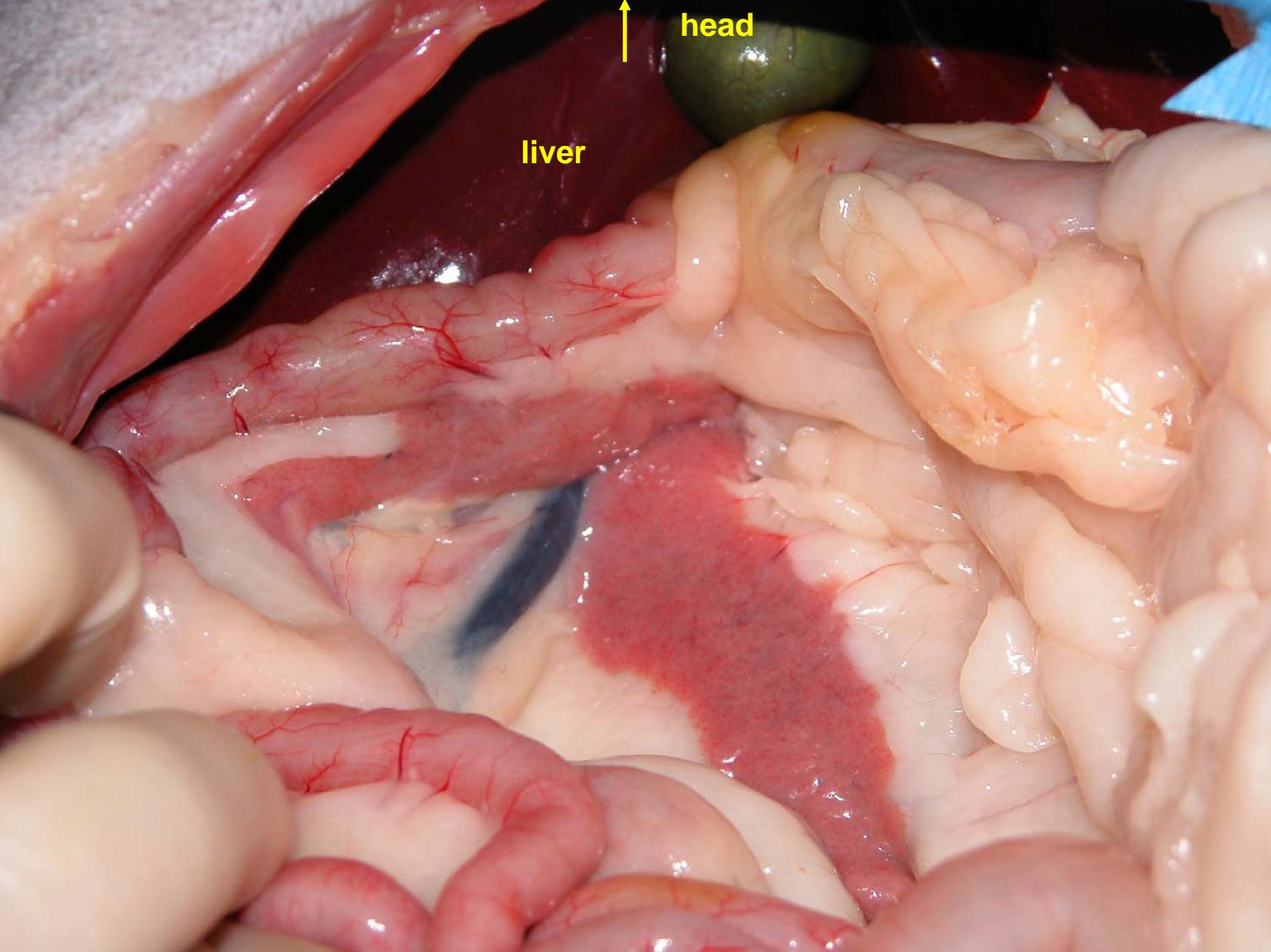

head

liver



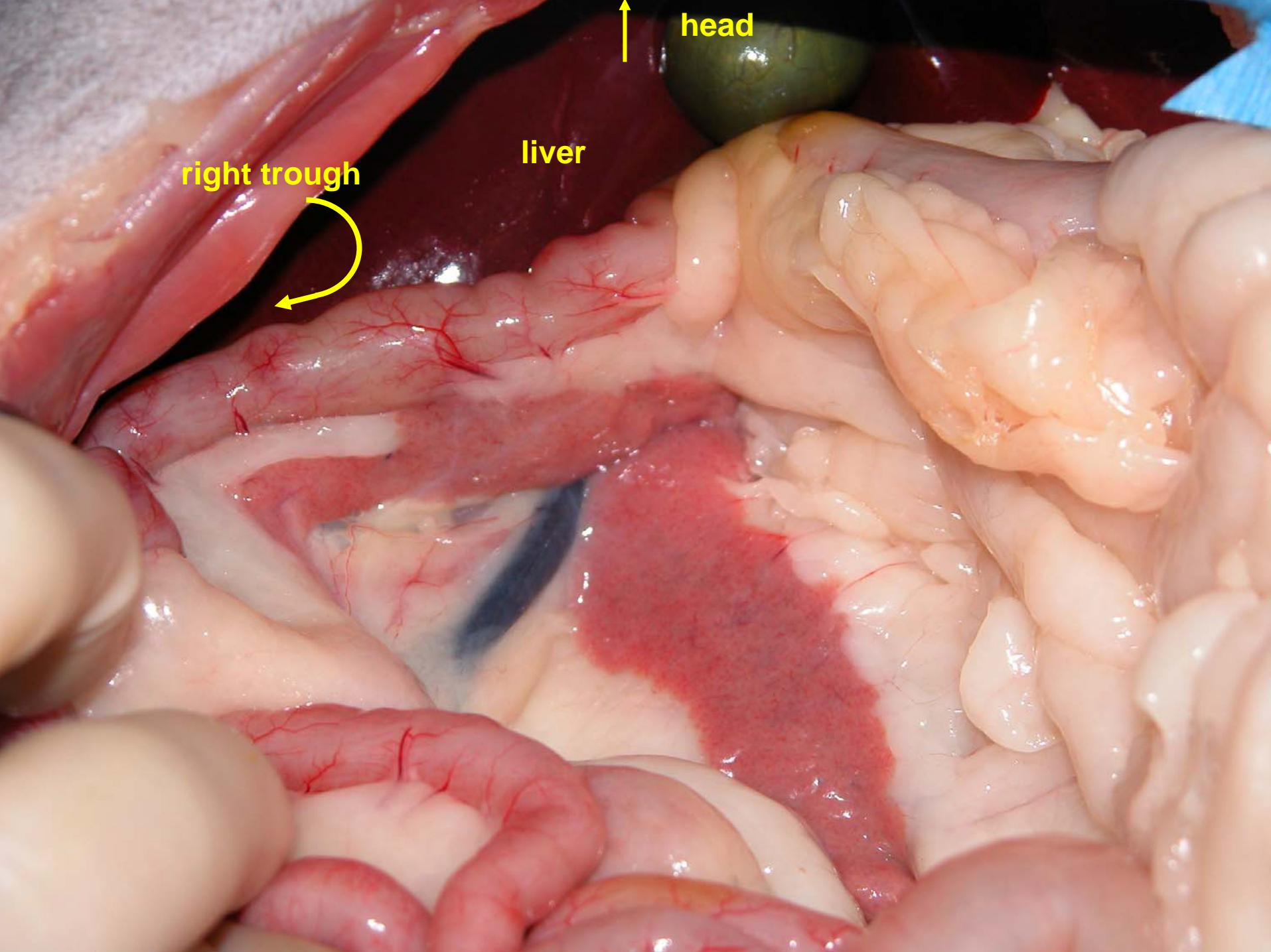

right trough

liver

head

